



Yemen Journal of Medicine

Table of Content

Volume 1, Issue 2, Jul-Dec 2022



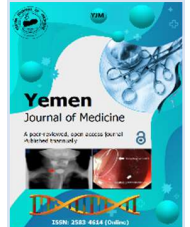

PERSPECTIVES

Extracorporeal membrane oxygenation: Is it another slower way to die?

Abdulsalam Saif Ibrahim, Tasleem Raza, Julia Gibson, Ibrahim Fawzy Hassan, Bruce L Davidson

Pages: 56-58

REVIEW ARTICLES

Khat (Catha edulis) as a risk factor for cardiovascular disorders: Controversies and facts

Gamal Aleemallah

Pages: 59-61

Robotic-assisted inguinal hernia repair: A historical review

Mahmood Al-Dhaheri, Reem Mubarak, Ahmed Al wali, Omer Al-Yahri

Pages: 62-64

Immunoglobulin G4-related disease: A narrative review

Abdo Qaid Lutf, Salah Mahdy

Pages: 65-68

ORIGINAL ARTICLES

Risk factors and outcomes of stroke in a tertiary hospital in Hadhramout Governorate, Yemen

Jamal M Basamed

Pages: 69-73

Knowledge, attitudes, and practices toward COVID-19 among Yemeni health care workers during the COVID-19 pandemic: A single-center survey in Al-Thawra Hospital, Ibb Governorate, Yemen

Ismaeel Al-Shoaibi, Basheer Ali Abdo, Nashwan Shaddad

Pages: 74-77

The prevalence of and risk factors for stroke among type 2 diabetes mellitus patients in Qatar: A hospital-based study

Gowri Karuppasamy, Shaikha Al Shokri, Aseel Sukik, Khaled Abdul-Kader Bacha

Pages: 78-81

The impact of implementing a pharmacy triage system on the reduction of patients' waiting time in the fourth floor outpatient pharmacy at Hamad General Hospital, Qatar

Abdel-Monem Badawi Yousif, Rania Obaydat, Abdel-Rahman Abbas, Adhem Rezk

Pages: 82-84

Episiotomy at the Asha'ab obstetric emergency center, Aden, Yemen: Prevalence, clinical profile, and complications

Nada Yusuf Khan, Sumaiya Abdullah Naji

Pages: 85-88

Attitudes, knowledge, and obstacles regarding medical research among medical students at the Faculty of Medicine and Health Sciences, Ibb University, Ibb, Yemen

Ismaeel Al-Shoaibi, Basheer Ali Abdo, Mohammed Abdo Abdullah

Pages: 89-92

CASE REPORTS

A case of acute ischemic stroke in moyamoya syndrome associated with Graves' disease: Is there a role for anti-dsDNA antibodies?

Sumaira Rafique, Koutaiba Rida Obaid, Islam Ahmed Hassan

Pages: 93-96

Iatrogenic splenic infarction after embolization of an anomalous artery supplying a pulmonary sequestration: A report of a rare case

Anand Kartha, Theeb O Sulaiman

Pages: 97-99

A case of bilateral Achilles tendon spontaneous rupture in a hemodialysis patient: Who is the real culprit? Acidosis? Or hyperparathyroidism?

Saifullah Khan, Muftah Othman, Mohammad Amin Elesawy

Pages: 100-102

A case of cyclophosphamide-induced posterior reversible encephalopathy syndrome: Is it dose-related side effect?

Theeb Osama Sulaiman, Ahmed K A Yasin, Abdellatif Ismail

Pages: 103-107

CLINICAL IMAGE

Bicuspid aortic valve, aortic coarctation, and infective endocarditis in a young adult male

Nouradden Noman Al-Jaber

Pages: 108-109

LETTER TO EDITOR

Tonsillolith – A rare cause of halitosis and odynophagia in a 9-year-old girl

Maher Mohamad Najm, Bashar Hasan Kayal, Abdalmalek Mohamad Najm, Mohamad Zaher Shaaban, Lama Ahmad Alyousef

Pages: 110-111

SPOT THE DIAGNOSIS

Life-threatening side effect of Amphotericin B

Ali Ibrahim Rahil

Pages: 112